Assiut University web-site: <u>www.aun.edu.eg</u>

## NANOMATERIALS IMPLANTATION FOR ACCELERATING BONE HEALING

## AHMED IBRAHIM <sup>1</sup>; ABDELNABY ELSHAHAWY <sup>2</sup>; KHALED M.A. HASSANEIN <sup>3</sup>; SHEREEN IBRAHIM ZAKARIA HUSSEIN <sup>4</sup> AND MOHAMMED M. A. SEMIEKA<sup>5</sup>

<sup>1</sup>Veterinary Teaching Hospital, Faculty of Veterinary Medicine, Assiut University, Assiut, Egypt. <sup>2</sup>Department of Physics, Faculty of Science, Assuit University, Assiut, Egypt.

<sup>3</sup> Department of Pathology and Clinical Pathology, Faculty of Veterinary Medicine, Assiut University, Assiut, Egypt.

<sup>4</sup> Department of Surgery, Anesthesiology and Radiology, Faculty of Veterinary Medicine, Al-Arish University, North Sinai, Egypt.

<sup>5</sup> Department of Surgery, Anesthesiology and Radiology, Faculty of Veterinary Medicine, Assiut University, Assiut, Egypt.

Received: 27 February 2023; Accepted: 18 March 2023

### ABSTRACT

The present study was conducted on 9 non-medicated, clinically healthy, adult mongrel male dogs. The dogs had no orthopedic abnormalities. Dogs were subjected to mid-diaphyseal circular bone defect (0.8 cm in diameter) in the left radius bones under general anesthesia. Dogs were divided randomly to be allocated into two groups, each of 3 dogs. The treated group (group T, n = 3), in which bone defects were implanted with the titanium oxide/graphene oxide/chitosan nanocomposite. The control group (group C, n = 3), in which bone defects were allowed for spontaneous healing. Dogs were subjected to clinical and radiographical evaluation 30 days postoperatively. All surgical procedures were conducted under the effect of total intravenous anesthesia (TIVA). Digital cranio-palmar and lateral views were taken for the operated limbs. Cortical defects and depth of the bone defects were recorded using the RadiAnt DICOM viewer version 1.1.2022 software. There was a significant decrease (P < 0.05) in the cortical defect in the treated group compared with the control groups 30 days postoperatively. The treated group recorded a significant decrease (P < 0.05) in 30 days compared to the baseline value. The depth of the bone defects decreased significantly (P < 0.05) in the treated group compared with the untreated group 30 days postinduction of the bone defects. There was a significant decrease (P < 0.05) in the treated group on 30 days compared to the baseline value. The titanium oxide/graphene oxide/chitosan nanocomposite accelerates the healing of bone defects.

Key words: Bone, defects, nanomaterials, healing, radiographic.

### **INTRODUCTION**

Organic and inorganic components are put together in a highly complicated structure to

make up bone. When it is damaged, the entire body can no longer operate, which has an adverse effect on how the body moves and performs its many functions (Wang and Yeung, 2017). Bone grafting, or implant transplantation from one site to another, is one surgical treatment used to repair such injury. Allograft, xenograft, or autograft bone grafts are all possible. The most common

*Corresponding author:* Shereen Ibrahim Zakaria *E-mail address:* shereen.ibrahim922@gmail.com *Present address:* Department of Surgery, Anesthesiology and Radiology, Faculty of Veterinary Medicine, Al-Arish University, North Sinai, Egypt.

treatment for bone injury is the autograft. Yet, due to its limited bone mass and handicapped structure, the autograft is less successful (Kheirallah and Almeshaly, 2016). The allograft may be a better option than autografting, which uses tissue from the donor's own body. Unfortunately, it commonly encounters some cases of immunology and disease (Venkatesan and 2010). The xenograft procedure Kim, involves implanting animal tissue into human tissue. Due to the significant danger of rabies and bone cancer, it is rarely done (Rossello et al., 2013).

Much progress has been made in the treatment of bone tissue loss in recent years. This is performed by placing biodegradable materials into the bone defect site. These implants encourage the regrowth of bone tissue, which gradually deteriorates and is then replaced by newer bone tissue (Islam *et al.*, 2017).

There is a lack of studies regarding the use of titanium oxide, graphene oxide, and chitosan nanocomposite for the implantation of bone defects. This was the motivation to perform this study. Therefore, the present study aimed to evaluate the titanium oxide/graphene oxide/chitosan nanocomposite material for accelerating bone healing in dogs through clinical and radiographical evaluation.

## MATERIALS AND METHODS

#### **Ethical approval:**

The present study was approved by The National Ethical Committee of the Faculty of

Veterinary Medicine, Assiut University, Assiut, Egypt.

#### **Experimental animals:**

The present study was conducted on 9 nonmedicated, clinically healthy, adult mongrel male dogs. The dogs had no orthopedic abnormalities, 14 to 15 Kg body weight (BW), and were aged 2 - 3 years. Dogs were housed in standard cages with feed and water ad libitum. Dogs were subjected to middiaphyseal circular bone defect (0.8 cm in diameter) in the left radius bones under general anesthesia.

#### **Experimental protocol:**

Dogs were divided randomly to be allocated into two groups, each of 3 dogs. The treated group (group T, n = 3), in which bone defects were implanted with the titanium oxide/ graphene oxide/ chitosan nanocomposite. The control group (group C, n = 3), in which bone defects were allowed for spontaneous healing. Dogs were subjected to clinical and radiographical evaluation 30 days postoperatively.

#### **Surgical procedures:**

All surgical procedures were conducted under the effect of total intravenous anesthesia (TIVA) using 10 mg/kg/h ketamine 5% and 1 mg/kg/h xylazine 2% (Ibrahim, 2017). A circular bone defect (0.8 cm) was made at the mid-diaphysis of the radius using the bone drill according to Minto *et al.* (2015). The bone defects were implanted with the nanocomposite material in the treated group (n = 3). The bone defects were left for spontaneous healing in the control group (n = 3) (Figure 1A-B).

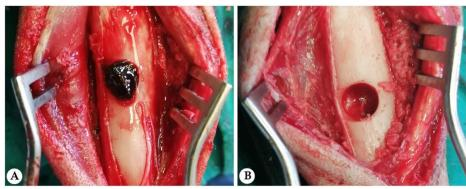

Figure 1: A): The bone defects were implanted with the nanocomposite material in the treated group. B): The bone defects were left for spontaneous healing in the control group.

#### **Clinical evaluation:**

Dogs were kept under clinical observation for 30 days.

#### **Radiographical evaluation:**

Digital cranio-palmar and lateral views were taken for the operated limbs. Cortical defect, and depth of the bone defects were recorded using the RadiAnt DICOM viewer version 1.1.2022 software.

#### Statistical analysis:

Data are represented as means  $\pm$  SE. Values with different small superscript letters in the same row for each parameter at different intervals are compared with time 0 and are significantly different (*P*<0.05) using oneway ANOVA followed by Dunnett's post hoc test. Values with different large superscript letters in the same column for each parameter between treated and control groups are significantly different (*P*<0.05) using unpaired t-test using GraphPad Prism software.

#### **Clinical evaluation:**

There were no recorded deaths or severe complications throughout the whole time of the study. By the end of the first week postoperatively, all dogs consumed their regular food.

#### **Radiographical evaluation:** Cortical Defects:

There was a significant decrease (P < 0.05) in the treated group compared with the control group 30 days postoperatively. The treated group recorded a significant decrease (P < 0.05) in 30 days compared to the baseline value (Table 1).

### Depth of the bone defect:

The depth of the bone defects decreased significantly (P < 0.05) in the treated group compared with the untreated group on 30 days post-induction of the bone defects. There was a significant decrease (P < 0.05) in the treated group on 30 days compared to the baseline value (Table 1).

#### RESULTS

| Table 1: The Cortical def | fect and depth of the bone | defects in the treated and control groups |  |
|---------------------------|----------------------------|---|--|
|                           |                            |   |  |

| Item            | Intervals (days)       | 0                      | 30                                    |
|-----------------|------------------------|------------------------|---------------------------------------|
| Cortical defect | Treated                | 8.23±0.10 a            | 5.46 ±0.17 <sup>b,A</sup>             |
|                 | Control<br>(Untreated) | 8.48±0.04 <sup>a</sup> | 7.57±0.05 <sup>a,B</sup>              |
| Depth           | Treated                | 4.22±0.11 a            | 2.26±0.12 b, A                        |
|                 | Control<br>(Untreated) | 4.78±0.19 ª            | 4.05±0.05 <sup>a</sup> , <sup>B</sup> |

## DISCUSSION

Many clinical situations, such as fractures or orthopedic procedures, can lead to the development of bone abnormalities. Patients should have their normal bone structure restored as soon as possible. Autografts and allografts are two commonly utilized traditional ways of bone repair, although they have limitations of their own, the supply of materials for autografts is limited, and they run the risk of donor site morbidity, in some cases, using allografts might be preferable, but their use is constrained by the risk of an immune reaction and infection spread (Damien and Parsons, 1991).

Although their safety, effectiveness, and efficacy are yet unknown, a variety of synthetic bone substitutes composed of metal, ceramics, polymers, etc., have been created to speed up and improve the process of bone regeneration (Langstaff et al., 2001). The last ten years have seen a substantial increase in the use of biomaterials to imitate the biological. mechanical. and structural characteristics of connective tissues (Silva et al., 2020). Many of these materials demonstrated the ability to activate genes for differentiation, extracellular matrix cell development, and osteogenesis because they resembled bone (Pina et al., 2015).

It has been noted that chitosan, a naturally occurring biopolymer produced from chitin, and several of its derivatives, including chitosan dihydrochloride, may function as bone substitutes, wound healing accelerators, antibacterial agents, and may exhibit hemostatic activity (Ezoddini-Ardakani et al., The stability in body fluids, 2012). biocompatibility, minimal cytotoxicity, and mechanical properties (Chen and Selloni, 2014; Lee et al., 2014). TiO2's ability to resist gives it great promise corrosion for application in bone implants (Fu and Mo, 2018; Garcia-Lobato et al., 2019).

Many studies have shown that the materials in the graphene family, with their sharp edges, functional chemical groups, and drugsynergistic effects, are capable of inhibiting the growth of bacteria. Moreover, it is difficult for the bone to successfully remodel and regenerate in an infected bone defect location (Cheng et al., 2018). To the best of our knowledge, there is a lack of studies regarding the evaluation of titanium oxide/graphene oxide/chitosan nanocomposite implantation for accelerated bone healing, so the present study demonstrated its effectiveness on the rate of bone healing.

In radiographic findings, there was a significant decrease (P < 0.05) in the treated group compared with the control groups 30 days postoperatively, as well as a significant decrease (P < 0.05) in the treated group on 30 days compared to the baseline value. Depth of the bone defects significantly decreased (P < 0.05) in the treated group compared with the untreated group 30 days post-induction of the bone defects, with a significant decrease (P < 0.05) on 30 days compared to the baseline value. This may be attributed to the area under the grafted material gradually filled with a new bone formation, good periosteal reaction, and callus formation in the defect ongoing near the completed healing process. This was in disagreement with other researchers who reported that complete healing of such bone defect needs 60 to 90 days to complete healing (Arrigoni et al., 2013; Calvo-Guirado et al., 2014; Kim et al., 2014; Guo et al., 2018; Valencia-Llano et al., 2021).

## CONCLUSION

Titanium oxide, graphene oxide, and chitosan nanocomposite accelerate the healing of bone defects.

## REFERENCES

Arrigoni, E.; De Girolamo, L.; Di Giancamillo,
A.; Stanco, D.; Dellavia, C.; Carnelli,
D.; Campagnol, M.; Domeneghini, C.
and Brini, A.T. (2013): Adipose-derived
stem cells and rabbit bone regeneration:

histomorphometric,

immunohistochemical and mechanical characterization. *Journal of orthopaedic science: official journal of the Japanese Orthopaedic Association*, *18*(2), 331– 339. <u>https://doi.org/10.1007/s00776-012-0349-y</u>

- Calvo-Guirado, JL.; Ram\_trez-Fern\_andez, MP.; Delgado-Ru\_tz, RA.; Mat\_e-S\_anchez, JE.; Velasquez, P. and De Aza, PN. (2014): Influence of Biphasic b-TCP with and without the use of collagen membranes on bone healing of surgically critical size defects.A radiological, histological, and histomorphometric study.Clin. Oral Impl. Res. 25, 2014, 1228–1238 doi: 10.1111/clr.12258.
- *Chen, X. and Selloni, A. (2014):* Introduction: titanium dioxide (TiO2) nanomaterials. Chem Rev, 114: 9281–9282
- Cheng, X.; Wan, Q. and Pei, X. (2018): Graphene Family Materials in Bone Tissue Regeneration: Perspectives and Challenges. Nanoscale Res Lett 13, 289 <u>https://doi.org/10.1186/s11671-018-</u> 2694-z
- Damien, C.J. and Parsons, J.R. (1991): Bone graft and bone graft substitutes: a review of current technology and applications. Journal of applied biomaterials: an official journal of the Society for Biomaterials, 2(3), 187–208. https://doi.org/10.1002/jab.770020307
- Ezoddini-Ardakani, F.; Navabazam, A.; Fatehi, F.; Danesh-Ardekani, M.; Khadem, S. and Rouhi, G. (2012): Histologic evaluation of chitosan as an accelerator of bone regeneration in microdrilled rat tibias. Dental research journal, 9(6), 694–699.
- Fu, Y. and Mo, A.A. (2018): Review on the Electrochemically Self-organized Titania Nanotube Arrays: Synthesis, Modifications, and Biomedical Applications. Nanoscale Res Lett 13, 187 (2018). <u>https://doi.org/10.1186/s11671-018-</u> 2597-z
- Garcia-Lobato, M.A.; Mtz-Enriquez, A.I.; Garcia, C.R.; Velazquez-Manzanares, M.; Avalos-Belmontes, F.; Ramos-Gonzalez, R. and Garcia-Cerda, L.A. (2019): Corrosion resistance and in vitro

bioactivity of dense and porous titania coatings deposited on 316L SS by spraying method, Applied Surface Science, Volume 484

- Guo, H.; Wang, C.; Wang, J. and He, Y. (2018): Lithium-incorporated deproteinized bovine bone substitute improves osteogenesis in critical- sized bone defect repair. Journal of biomaterials applications, 32(10), 1421–1434. <u>https://doi.org/10.1177/0885328218768</u> 185
- *Ibrahim, A. (2017):* Evaluation of total intravenous anesthesia by ketaminexylazine constant rate infusion in dogs: A novel preliminary dose study. Vet Med Open J. 2017; 2(2): 38-44. doi: 10.17140/VMOJ-2-114.
- Kheirallah, M.; Almeshaly, H. and Kheirallah, Mouetaz (2016): "Bone graft substitutes for bone defect regeneration," A Collective Review. International Journal of Dentistry and Oral Science (IJDOS), .03. 247-257. 10.19070/2377-8075-1600051
- *Kim, T.H.; Kim, S.H.; Sándor, G.K. and Kim, Y.D. (2014):* Comparison of platelet-rich plasma (PRP), platelet-rich fibrin (PRF), and concentrated growth factor (CGF) in rabbit-skull defect healing. *Archives of oral biology, 59*(5), 550–558. <u>https://doi.org/10.1016/j.archoralbio.201</u> <u>4.02.004</u>
- Langstaff, S.; Sayer, M.; Smith, T.J. and Pugh, S.M. (2001): Resorbable bioceramics based on stabilized calcium phosphates. Part II: evaluation of biological response. *Biomaterials*, 22(2), 135–150. <u>https://doi.org/10.1016/s0142-</u> 9612(00)00139-3
- Lee, K.; Mazare, A.; Schmuki, P. Chem. Rev. (2014): dx.doi.org/10. 1021/cr500061m.
- Minto, B.W.; Prada, T.C.; Marinho, P.V.T.; Zani, C.C. and Menezes, M.P.D. (2015): Successful use of autogenous bone graft for the treatment of a radius-ulna nonunion in an amputee dog, Arq. Bras. Med. Vet. Zootec., v.67, n.4, p.979-983, 2015.
- Pina, S.; Oliveira, J.M. and Reis, R.L. (2015): Natural-based nanocomposites for bone tissue engineering and regenerative medicine: a review. Advanced materials

(Deerfield Beach, Fla.), 27(7), 1143–1169.

https://doi.org/10.1002/adma.201403354

- Rossello, Fernando; Tothill, Richard; Britt, Kara; Marini, Kieren; Falzon, Jeanette; Thomas, David; Peacock, Craig; Marchionni, Luigi; Li, Jason; Bennett, Samara; Tantoso, Erwin; Brown, Tracey; Chan, Philip; Martelotto, Luciano and Watkins, D. (2013): Next-Generation Sequence Analysis of Cancer Xenograft Models. PloS one. 8. e74432. 10.1371/journal.pone.0074432.
- Silva, M.; Ferreira, F.N. and Alves, N.M. (2020): Biodegradable polymer nanocomposites for ligament/tendon tissue engineering. J Nanobiotechnol 18, 23 <u>https://doi.org/10.1186/s12951-019-0556-1</u>
- Valencia-Llano, Carlos Humberto; Moisés A. Solano, and Carlos David Grande-Tovar (2021): "Nanocomposites of Chitosan/Graphene Oxide/Titanium Dioxide Nanoparticles/Blackberry Waste Extract as Potential Bone Substitutes" Polymers 13, no. 22: 3877. https://doi.org/10.3390/polym13223877
- Venkatesan, J. and Kim, S.K. (2010): Chitosan composites for bone tissue engineering--an overview. Marine drugs, 8(8), 2252– 2266.

https://doi.org/10.3390/md8082252

Wang, Wenhao, and Kelvin W K Yeung (2017): "Bone grafts and biomaterials substitutes for bone defect repair: A review." *Bioactive materials* vol. 2,4 224-247. 7 Jun. 2017, doi:10.1016/ j.bioactmat.2017.05.007

زرع المواد الجزيئية لتسريع إلتئام العظام

# أحمد ابراهيم عبد الحميد ابراهيم ، عبد النبى محمد قطب الشهاوى ، خالد محمد أحمد حسانين ، شيرين إبراهيم زكريا حسين ، محمد محمد عبد الرحمن سميكة

E-mail: shereen.ibrahim922@gmail.com Assiut University web-site: www.aun.edu.eg

أجريت الدراسة الحالية على 9 كلاب ذكور غير معالجة، صحية سريريًا، هجين بالغ. لم يكن لدى الكلاب أي تشوهات في العظام. تعرضت الكلاب لنخر عظمي دائري متوسط الشكل (قطره 0.8 سم) في عظام نصف القطر الأيسر تحت التخدير العظم. تعرضت الكلاب الي مجموعتين بشكل عشوائي, كل واحدة متكونه من 3 كلاب (s = n), المجموعة المعالجة Treated العام. تم زرع النخر العظمي بأكسيد التيتانيوم / أكسيد الجرافين / مركب الشيتوسان) والمجموعة الطابطة (الغير معالجة) (حيث تم زرع النخر العظمي بأكسيد التيتانيوم / أكسيد الجرافين / مركب الشيتوسان) والمجموعة الطابطة (الغير معالجة) (حيث تم زرع النخر العظمي بأكسيد التيتانيوم / أكسيد الجرافين / مركب الشيتوسان) والمجموعة الطابطة (الغير معالجة) (حيث تم زرع النخر العظمي بأكسيد التيتانيوم / أكسيد الجرافين / مركب الشيتوسان) والمجموعة الطابطة (الغير معالجة) الكلاب للتقيم السريري والشعاعي بعد 30 يومًا من الجراحة. أجريت جميع العمليات الجراحية تحت تأثير التخدير الوريدي الكلاب للتقيم السريري والشعاعي بعد 30 يومًا من الجراحة. أجريت جميع العمليات الجراحية تحت تأثير التخدير الوريدي الكلي (TIVA). تم إلتقاط أفلام أشعة رقمية الجميع أماكن النخر العظمي بالرجل الأمامية بجميع المجموعات, تم تسجيل الخلل الكلي (TIVA). تم إلتقاط أفلام أشعة رقمية الجميع أماكن النخر العظمي بالرجل الأمامية بجميع المجموعات, تم تسجيل الخل العلي وعمق عيوب العظام بأستخدام برنامج RadiAnt DICOM viewer الأمامية بجميع المجموعة الدراسة انخفاض معنوي في الخلل القشري في المحموعة المعالجة (20.0 P > 0) مقارمة مع المجموعة الطابطة بعد 30 يوم من الجراحة. الجراحة العظمي عار حقيق أول الذل العهري على مالي الخلي الخدوس معنوي في الخل الغور معن عمق انخل معنوي أول معنوي أول مالي الخدوس معلي الخل الخوس معنوي في الخل القشري في المحموعة المعالجة (20.0 P > 0) مقارمة مع المجموعة الأساس. انخفض عمق انخفاض معنوي في الخل المجموعة المعالجة الخوص مالي الجراحة. علي مالي معنوي في الخل مالي معروي في الحراسة علي مالي معاري وعمق عوم الخوس معنوي أول المحموعة المعالجة (20.0 P < 0.05) مقارمة مع المجموعة الأساس. انخفض عمق عيوب العظام معنوي (20.0 P < 0.05) في المجموعة المعالجة خلال 30 يوماً مقارنة مع المابطة بعد 30 يوم من الجراحة. كان هنكك الخل الخفاض معنوي (20.0 P < 0.05) في المجموعي ال